**Figure 1** Minor chipping of an all-ceramic single crown (distolingual).



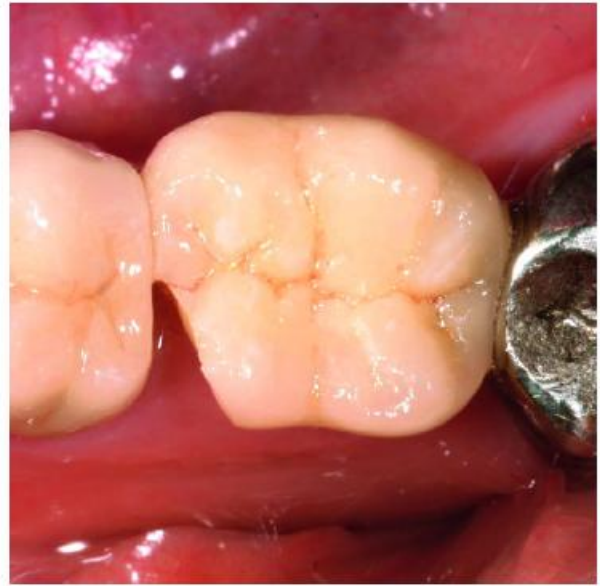

**Figure 2** Major chipping of an all-ceramic single crown (mesiolingual).